

DOI: <https://doi.org/10.34921/amj.2025.1.012>

YUMURTALIQ POLİKİSTOZU SİNDROMU OLAN QADINLARDA YUMURTALIQLARIN QURULUŞUNUN VƏ FUNKSİYASININ SONOQRAFİK XÜSUSİYYƏTLƏRİ

F.İ.Kulikova¹, R.Y.Abdullayev², V.Q.Karpenko², T.S.Golovko³,
A.G.Kiriçenko⁴, T.V.Leşşeva⁵, M.A.Dovhal⁵, N.V.Tomax⁴, D.P.Leşşev⁵

¹Dnepropetrovsk vilayət Klinik Xəstəxanası, Dnepr, Ukrayna;

²Xarkov Milli Tibb Universiteti, Xarkov, Ukrayna;

³Milli Xərçəng İnstitutu, Kiyev, Ukrayna;

⁴Ukrayna Səhiyyə Nazirliyinin Tibbi və Sosial Əlillik Problemləri İnstitutu, Dnepr, Ukrayna;

⁵Dnepr Tibb və İctimai Sağlamlıq İnstitutu, Dnepr, Ukrayna

Xülasə. Məqalədə yumurtalıq polikistozu sindromu (YPS) olan qadınlarda yumurtalığın struktur-funksional dəyişikliklərinin dupleks-skanlaşdırma yolu ilə tədqiqinin nəticələri əks etdirilmişdir. Bu məqsədlə aparılan tədqiqatda yaşı 18-dən 27-yə qədər olan 124 xəstə cəlb edilmişdir. Onlarda yumurtalıqların həcmi 10 sm³-dən çox və bir sonoqrafik kəsikdə 2-9 mm ölçülü 12-dən artıq follikul olmuşdur. Dinamik müşahidə zamanı yumurtalıqlarda yetişmiş follikul qeydə alınmamış, menstrual tsikl isə qeyri-müntəzəm olmuş 92 qadın **birinci** tədqiqat qrupuna (YPS) daxil edilmişdir. **İkinci** (II) tədqiqat qrupuna çox follikullu yumurtalıqlar (**ÇFY**) aşkar edilmiş, follikullarının yetişməsi orta fazada olan və ya dominant follikul qeydə alınan, lakin ovulyasiya baş verməyən 32 qadın daxil edilmişdir. Menstruasiyası normal keçən 28 qadın kontrol qrupunu təmsil etmişdir.

Dupleks-skanlaşdırma üsulu ilə aparılmış müayinənin nəticələrinin müqayisəsi göstərmişdi ki, I qrupda (YPS) olan qadınlarda II qrupla (**ÇFY**) müqayisədə yumurtalıqların həcmi 14 sm³-dən çox, bir sonoqrafik kəsikdə follikulların sayı 15-dən çox olmuş yumurtalıq stromasının artan vaskulyarizasiyası əhəmiyyətli dərəcədə daha intensiv olmuşdur. İkinci qrupda yetişmiş və ya dominant follikulların görünüşü yumurtalıqların multifollikulyarlığının funksional xarakter daşdığını göstərir və bu klassik polikistik əlamət deyil.

Açar sözlər: reproduktiv yaş, endoçerviksin dövrü dəyişiklikləri, ultrasonoqrafiya

Ключевые слова: репродуктивный возраст, циклические изменения эндоцервикса, ультрасонография

Key words: reproductive age, cyclic changes of endocervix, ultrasonography

SONOGRAPHIC FEATURES OF STRUCTURE AND FUNCTION OF OVARIES IN POLYCYSTIC OVARY SYNDROME

F.I.Kulikova¹, R.Ya.Abdullaiev², V.G.Karpenko², T.S.Golovko³,
A.G.Kyrychenko⁴, T.V.Leshcheva⁵, M.A.Dovhal⁵, N.V.Tomakh⁴, D.P.Leshchev⁵

¹Dnipropetrovsk Regional Clinical Hospital, Dnipro, Ukraine;

²Kharkiv National Medical University, Kharkiv, Ukraine;

³National Cancer Institute, Kyiv, Ukraine;

⁴Ukrainian State Research Institute of Medical and Social Disability Problems of the Ministry of Health of Ukraine;

⁵Dnipro Institute of Medicine and Public Health, Dnipro, Ukraine

The article presents the results of duplex scanning of structural and functional changes in the ovaries in women with polycystic ovary syndrome (PCOS). For this purpose, 124 patients aged 18 to 27 years were included in the study. Their ovarian volume exceeded 10 cm³, the number of follicles measuring 2-9 mm on one sonographic section was more than 12 pieces. During dynamic observation, 92 women with the absence of a maturing follicle and the presence of an irregular menstrual cycle were included in group I (PCOS). And group II (multifollicular ovaries – MFO) was composed of 32 women who had a maturing or dominant follicle in the middle of the follicular phase, but ovulation did not occur. 28 women with a normal menstrual

cycle made up the control group.

Comparison of duplex scanning results showed that among women of group I (PCOS) compared to group II (MFO), the volume of ovaries is more than 14 cm³, the number of follicles on one sonographic section is more than 15 pieces, and increased vascularization of the ovarian stroma are found significantly more often. In the second group, the appearance of a maturing or dominant follicle indicates that the multifollicularity of the ovaries is functional in nature, and this is not classic polycystic disease.

Among the women of reproductive age, one of the most common endocrine pathologies is Polycystic Ovary Syndrome (PCOS). Depending on the diagnostic criteria used, the prevalence of PCOS is 5-15%. According to the consensus of many specialized medical societies, the diagnosis of PCOS should be based on the presence of at least 2 of the following 3 criteria: chronic anovulation, hyperandrogenism, and polycystic ovaries. It should be noted that some thyroid disorders, hyperprolactinemia, and non-classic congenital adrenal hyperplasia can mimic the above features of PCOS [1–3]. Accurate diagnosis of PCOS often requires multiple repeated studies, participation of different specialists, and dynamic observation. All this takes a long time and improper treatment can contribute to the progression of the disease [4–6]. PCOS is associated with many diseases, including infertility, metabolic syndrome, obesity, impaired glucose tolerance, type 2 diabetes, cardiovascular risk, depression, endometrial cancer, and non-alcoholic fatty liver disease/non-alcoholic steatohepatitis [7].

PCOS is a multifactorial disease. Two popular hypotheses postulate that individuals with a genetic predisposition exposed to certain factors exhibit features of PCOS. The most common of these are obesity and insulin resistance [8]. Among all the pathophysiological mechanisms of PCOS, functional hyperandrogenism predominates. Two thirds of PCOS manifestations have typical functional ovarian hyperandrogenism, characterized by dysregulation of androgen secretion with an excessive response of 17-hydroxyprogesterone to gonadotropin stimulation [9]. 3]. Accurate diagnosis of PCOS often requires multiple repeated tests, participation of different specialists, and dynamic observation. All this takes a long time, and incorrect treatment can contribute to the progression of the disease [4–6]. Many diseases are associated with PCOS, including infertility, metabolic syndrome, obesity, impaired glucose tolerance, type 2 diabetes, cardiovascular risk, depression,

endometrial cancer, and non-alcoholic fatty liver disease/non-alcoholic steatohepatitis [7].

Functional ovarian hyperandrogenism PCOS presents with the primary features: hyperandrogenism, oligo anovulation, and polycystic ovary morphology. Functional ovarian hyperandrogenism is multifactorial, with a combination of hereditary and environmental factors. Causes for this dysregulation include insulin excess, which is known to sensitize the ovary to luteinizing hormone (LH) by interfering with the process of homologous desensitization to LH in the normal ovulation cycle as well as an intrinsic imbalance among intraovarian regulatory systems [8–10].

A cycle length of more than 35 days suggests chronic anovulation, but a cycle length between 32 to 35–36 days needs to be assessed for ovulatory dysfunction. The threshold for oligomenorrhea is 35 days cycles in adults and 40 days in adolescents. A patient with cycles shorter than 35 days can be assessed by measuring progesterone levels in the mid-luteal phase [11].

Ovarian morphology assessment is more accurate when done by transvaginal ultrasound. New ultrasound machines allow the diagnosis of PCOM in patients having at least 25 small follicles (2 mm to 9 mm) in the whole ovary. Ovarian size at 10 ml remains the normal size cutoff. 2004 Rotterdam criteria indicate PCOM by at least 12 follicles measuring 2 mm to 9 mm in the ovary or increased ovarian size more than 10 ml. Ultrasound technology has advanced and can improve the diagnosis of PCOS. Androgen Excess and PCOS Society have reviewed current data and published updated guidelines for PCOM diagnosis, increasing follicle count to 25. Ovary size has not been modified. Recent studies have shown that measurement of anti-Müllerian hormone levels may be useful in determining the diagnosis of PCOS when accurate ovarian ultrasound is not available [12].

The purpose of the study is to study the features of structural and functional changes in the ovaries in polycystic ovary syndrome using

duplex scanning.

Material and methods. 124 female with menstrual irregularities, aged 18-27 years were recruited in the study. All women had a sexual life, 26 of them were married, 98 – unmarried. Females with diabetes mellitus, thyroid and adrenal disorders and on hormonal replacement therapy were excluded from the study. Menstrual irregularities were defined as; chronic anovulation as amenorrhea of 3 months duration or oligomenorrhea as intermenstrual interval > 35 days. Regular menstruation was defined as a 21-35 days and no more than a 4-day difference in duration between cycles.

In all women, the level of anti-Müllerian, follicle stimulating and luteinizing hormones, their ratio, prolactin, 17-OH-progesterone was defined. All women had the ultrasound criteria of PCO: the presence of 12 or more 2-9 mm ovarian follicles on the longitudinal section and ovarian volume of more than 10 cm³. Hirsutism was registered in 15 (12.1%) women with polycystic ovaries. The comparative group (CG) consisted of 28 reproductively healthy women aged 19 - 25 years with a regular menstrual cycle, normal ovarian size and cyclic changes in them.

Duplex scanning was performed transvaginally on the 4th-6th and 8th-10th days of the menstrual cycle, and in the absence of menstruation on any day. In order to study the cyclic changes in the ovaries, each woman was examined 2 to 5 times, depending on the presence or absence of menstruation. Based on three measurements (length, thickness and width), the volume of the ovaries was calculated, and the number of follicles in one ultrasound section was determined. Follicles measuring 2-9 mm were included in the calculation.

Under the control of color Doppler, blood flow was recorded in the stroma of the ovaries. The number of vessels to be visualized was more than 5 mm in length, more than 1.5 mm in width, to assess the degree of vascularization. Vascularization of the strengthened was considered, if the number of imaged large vessels was more than 6 pieces. Measurement of blood flow parameters was carried out in pulsed Doppler mode 3-5 times in different parts of the stroma. The highest systolic blood flow velocity and resistance index, their averaged value were taken into account.

Duplex scanning was carried out using a Philips HD-11 ultrasound machine with a transvaginal sensor in a frequency mode of 4-9 MHz. Statistical analysis was carried out using the nonparametric Mann-Whitney method. If the p value <0.05, the difference between the compared groups was considered statistically significant.

Results and discussion. In 92 examined women, the number of follicles 2-9 mm in size

on the longitudinal echographic section was more than 12 pieces, the volume of the ovary (DxLxWx0.52) exceeded 10 cm³, all had irregularities in the menstrual cycle in the form of oligo- or amenorrhoea, and under dynamic observation the diameter of the follicles did not exceed 9 mm. These women made up the I group - polycystic ovary syndrome (PCOS). In 32 women, also the number of follicles 2-9 mm in size exceeded 12 pieces, the volume of the ovary more than 10 cm³, in 13 of them there were disorders of the menstrual cycle. Dynamic observation in 23 cases recorded a ripening follicle, in 7 cases – the dominant follicle, in 2 – the yellow body. In 7 women, luteinization of the neovulatory follicle was noted and in 2 – insufficiency of the luteal phase. These women made up the II group – multifollicular ovaries (MFO). The control group (CG) consisted of 28 healthy women with the number of 2-9 mm follicles less than 10 pieces on the ultrasonographic slices, the ovary volume less than 10 cm³, the normal menstrual cycle and physiological changes (Table 1). As can be seen from the table, among the women with polycystic ovaries, the peripheral location of the ovaries was noted in 53 (57,6±5,1%) cases, displaced in 39 (42,4±5,1%) cases (p < 0,01), in patients with MFO, on the contrary, in 13 (40,6±8,7%) and in 19 (59,4±6,5%) cases (p<0,05), among the women of control group – in 23 (82,1±7,2%) and in 5 (17,9±7,2%) cases respectively (p<0,001). An increase in the echogenicity of the stroma was recorded in 48 (52,2±5,2%) women of the I group (p < 0,001), in 11 (34,4±8,4%) women of the II group and in 2 (7,1±4,8%) of the control group.

The number of follicles within the limits of 13-15 was registered in 42 (45,6±5,1%) of women of the I group, 23 (71,9±7,9%) of women of the II group (p<0,01), and more than 15 follicles – in 49 (53,3±5,2%) and in 9 (28,1±7,9%) women (p<0,001), respectively. The volume of the ovary less than 10 cm³ in the II group was noted in 10 (31,2±8,2%) cases, in all patients of control group (p<0,001), respectively. In all women with PCOS, the ovary volume exceeded 10 cm³, within 11-14 cm³ it was recorded in 51 (55,4±5,2%), more than 14 cm³ in 41 (44,6±5,2%) cases, in 17 (53,2±8,8%) cases of II group respectively.

Table 1. Ultrasound parameters of ovaries in the 4th-6th days of the menstrual cycle with follicle sizes of 2-9 mm

Ultrasonographic parameters	PCOS (n = 92)	MFO (n = 32)	The healthy women (n = 28)
	1	2	3
Peripheral arrangement of follicles	53 (57,6 ± 5,1%)	13 (40,6 ± 8,7%)	23 (82,1±7,2%) P ₃₋₁ < 0,01 P ₃₋₂ < 0,001
Displaced arrangement of follicles	39 (42,4 ± 5,1%) P ₁₋₃ < 0,01	19 (59,4 ± 8,7%) P ₂₋₃ < 0,001	5 (17,9±7,2%)
Increased echogenicity of the stroma	48 (52,2 ± 5,2%) P ₁₋₃ < 0,001	11 (34,4 ± 8,4%) P ₂₋₃ < 0,01	2 (7,1 ± 4,8%)
Number of follicles 13-15	42 (45,6 ± 5,1%)	23 (71,9 ± 7,9%) P ₂₋₁ < 0,01	-
Number of follicles > 15	49 (53,3 ± 5,2%) P ₁₋₂ < 0,01	9 (28,1 ± 7,9%)	
Ovaries volume < 10 cm ³	-	10 (31,2 ± 8,2%)	34 (100,0 ± 1,9%)
Ovaries volume 11-14 cm ³	51 (55,4 ± 5,2%)	17 (53,2 ± 8,8%)	
Ovaries volume > 14 cm ³	41 (44,6 ± 5,2%) P ₁₋₂ < 0,001	5 (15,6 ± 6,4%)	
Average volume of ovary (cm ³)	18,9 ± 3,6 P ₁₋₃ < 0,01	11,8 ± 2,7 P ₂₋₃ < 0,01	6,1 ± 1,8
Enhanced vascularization of ovarian stroma	36 (39,1 ± 5,1%) P ₁₋₂ < 0,01 P ₁₋₃ < 0,001	6 (18,9 ± 6,9%) P ₂₋₃ < 0,05	
Vmax, cm/c	49,3 ± 8,6 P ₁₋₃ < 0,001	35,7 ± 7,2 P ₂₋₃ < 0,05	21,2 ± 4,6
IR	0,48 ± 0,03 P ₁₋₃ < 0,05	0,54 ± 0,03	0,59 ± 0,04

The number of follicles within the limits of 13-15 was registered in 42 (45,6±5,1%) of women of the I group, 23 (71,9±7,9%) of women of the II group (p<0,01), and more than 15 follicles – in 49 (53,3±5,2%) and in 9 (28,1±7,9%) women (p<0,001), respectively. The volume of the ovary less than 10 cm³ in the II group was noted in 10 (31,2±8,2%) cases, in all patients of control group (p<0,001), respectively. In all women with PCOS, the ovary volume exceeded 10 cm³, within 11-14 cm³ it was recorded in 51 (55,4±5,2%), more than 14 cm³ in 41 (44,6±5,2%) cases, in 17 (53,2±8,8%) cases of II group respectively.

In 23 healthy women in the early proliferative phase of the menstrual cycle along the periphery of the ovary several follicles with dimensions of 4-8 mm are

visualized. In 5 cases, the follicles are also located in the central zone of the stroma. In the middle proliferative phase appears ripening follicle, and in the periovulatory period - the dominant follicle.

In more than half of cases of polycystic ovary syndrome, antral follicles of 2-9 mm were located along the periphery, an increase in stromal echogenicity was noted. Follicles can be located in one ovary along the periphery, in another mixed type (Fig. 1-3). Regardless of the localization of the follicles, the main difference of PCOS was the absence of a ripening follicle under dynamic observation. In the presence of a follicle more than 10 mm, a dynamic observation was carried out. In the II group of patients, in contrast to group I, the ripening or dominant follicle in the ovary was recorded (Fig. 4).

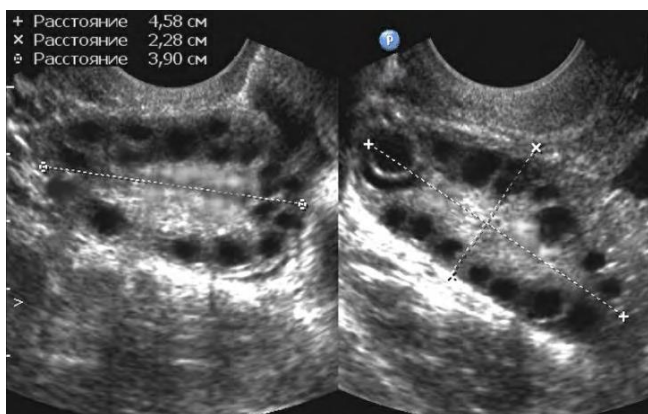

Fig. 1. The main echographic type of PCOS. On the periphery of the ovary are more than 16 follicles 2-6 mm. Echogenicity of the ovary stroma is increased.



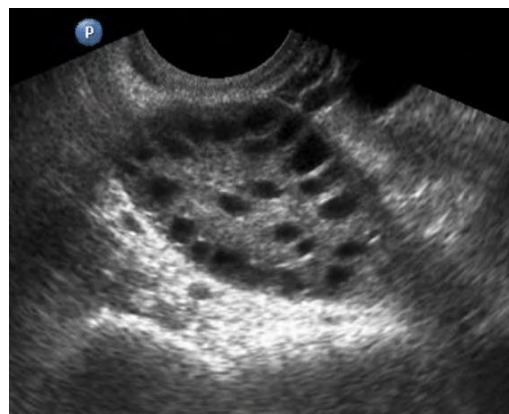

Fig. 2. Mixed type of location of antral follicles in a woman with PCOS. Antral follicles 2-7 mm are located in the stroma and along the periphery of the ovary.

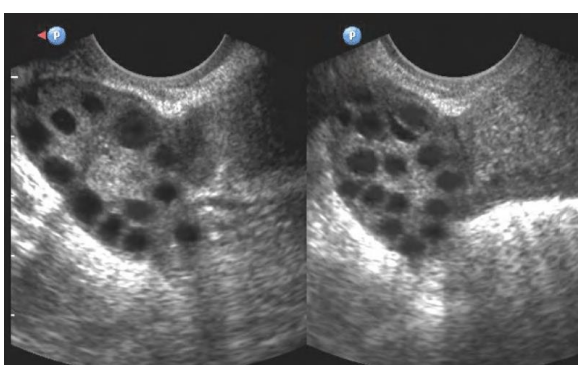

Fig. 3. PCOS. Peripheral type of localization of the follicles in the right ovary, mixed type – in left ovary.

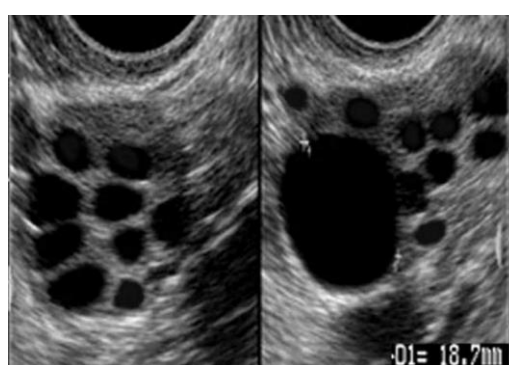

Fig. 4. Multifollicular ovaries. In the left ovary, the dominant follicle is visualized.

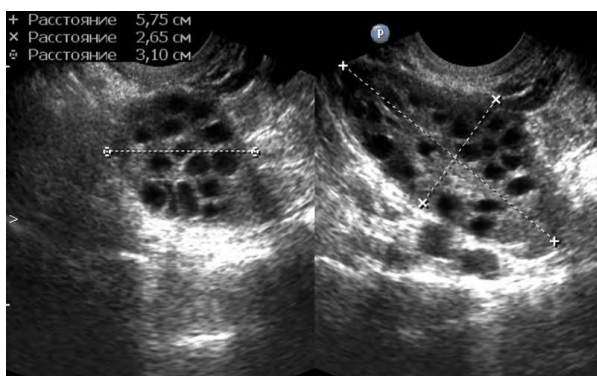

Fig. 5. Polycystic ovary syndrome. The mixed type of follicles localization. The volume of the ovary is 24.6 cm^3 ($5.75 \times 2.65 \times 3.1 \text{ cm} \times 0.52$)

In the I group of women, the volume of the ovaries varied within $11.5\text{--}24.3 \text{ cm}^3$ (an average of $18.9 \pm 3.6 \text{ cm}^3$), and in the II group – $8.7\text{--}14.9 \text{ cm}^3$ (an average of $11.8 \pm 2.7 \text{ cm}^3$), respectively. The greatest increase in the volume of the ovaries was noted at women with a mixed type of localization of the follicles (Fig. 5). There were no statistically significant differences in the volumes

between these groups. However, in the I and II groups the volume of the ovaries was significantly ($P < 0.01$) higher than the parameters of the control group.

When studying the degree of vascularization in the ovarian stroma, we took into account the number of color linear tubular structures more than 2 mm wide, the maximum systolic velocity (V_{max}) and the index of peripheral resistance (RI) to the blood flow. The presence of color reflections in the stroma less than 5 was considered weak, 5-8 – moderate and more than 8 – enhanced vascularization. In the group with PCOS in 37 women, the number of such color reflections in the ovary stroma was more than 10 and, on the whole, significantly more than in the second and control groups.

Enhanced vascularization of ovarian stroma was recorded in 36 ($39.1 \pm 5.1\%$) cases of I group, in 6 ($18.9 \pm 6.9\%$) cases of II group, respectively (Fig. 6). The average systolic velocity of blood flow in ovary in I group was



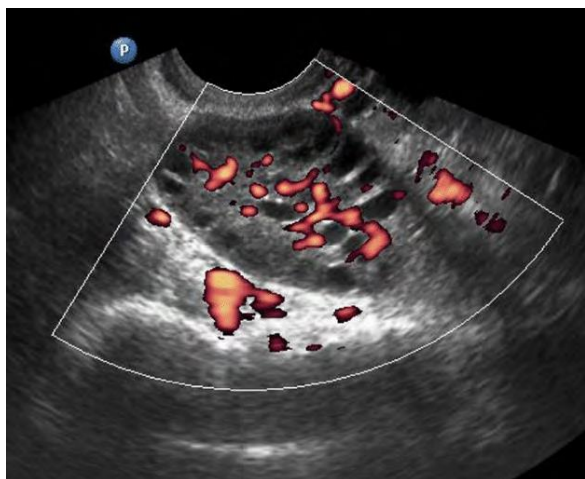

Fig. 6. Polycystic ovary syndrome. Enhanced vascularization of the ovary stroma

49,3±8,6 cm/c, in II group – 35,7±7,2 cm/c, in control group – 21,3±4,6 cm/c, respectively. The average resistive index (RI) of blood flow in ovary in I group was 0,48±0,03, in II group – 0,54±0,03, in control group – 0,59±0,04, respectively ($P_{1-3} < 0.05$).

Discussion

Transvaginal ultrasound examination allows obtaining higher quality images of the structures of the body and cervix of the uterus, the follicular apparatus, both in fertile women and in women with suspected polycystic disease [13, 14]. The ultrasound criteria for polycystic ovary syndrome, created in 2003 in the Rotterdam European Society of Reproductive Medicine and Human Embryology/American Society of Reproductive Medicine, are controversial because they expand the number of women who meet the criteria of PCOS and allow the creation of two phenotypic types [15]. These criteria assume that if a follicle with a diameter greater than 10 mm appears in the ovaries, it is necessary to repeat the studies to exclude PCOS. Among our patients, in 32

cases appeared ripening or dominant follicles. With further dynamic ultrasound observation, none of these women had ovulation. The peripheral distribution of follicles in “string of pearls” and hyperechogenicity of the stroma are classical ultrasound features [16]. Among our patients with PCOS, peripheral distribution of follicles was noted only in 57.2% of cases, and in 42.8% – a mixed distribution.

We further studied the features of vascularization of the stroma of the polycystic ovaries. Intensified vascularization of the stroma in PCOS is observed significantly more often than with PCO and in fertile women, which indicates the presence of stromal hyperplasia in PCOS. The maximum systolic blood flow velocity in the stroma in PCOS was significantly higher than in women with PCO, and the peripheral resistance index was vice versa.

Conclusion

1. The most characteristic structural changes in the polycystic ovary syndrome include: a mixed type of distribution of follicles, their number is more than 15 on the echographic section, and the ovary volume is more than 14 cm³.

2. The characteristic functional indicators of the syndrome of polycystic ovaries include: the absence of a ripening follicle during the menstrual cycle, an increase in the number of color vascular signals, an increase in the maximum systolic velocity of more than 50 cm/s, a decrease in peripheral resistance to blood flow of less than 0.51.

3. Only a combination of elevated levels of AMH, the presence of menstrual irregularities and ultrasound criteria will allow to establish a phenotypic variant of PCOS and determine the tactics of treatment.

Conflict of interest

The authors declared no potential conflicts of interest with respect to the research, authorship, and/or publication of this article.

REFERENCES

1. Xie J, Burstein F, Garad R, Teede HJ, Boyle JA. Personalized Mobile Tool AskPCOS Delivering Evidence-Based Quality Information about Polycystic Ovary Syndrome // *Semin Reprod Med.* 2018 Jan;36(1):66-72.
2. Boyle JA, Xu R, Gilbert E, Kuczynska-Burggraf M, Tan B, Teede H, Vincent A, Gibson-Helm M. Ask PCOS: Identifying Need to Inform Evidence-Based App Development for Polycystic Ovary Syndrome. *Semin Reprod*

- Med. 2018 Jan;36(1):59-65.
3. Misso ML, Tassone EC, Costello MF, Dokras A, Laven J, Moran LJ, Teede HJ. International PCOS Network. Large-Scale Evidence-Based Guideline Development Engaging the International PCOS Community // *Semin Reprod Med.* 2018 Jan;36(1):28-34.
 4. Ding DC, Chen W, Wang JH, Lin S.Z. Association between polycystic ovarian syndrome and endometrial, ovarian, and breast cancer: A population-based cohort study in Taiwan // *Medicine (Baltimore).* 2018 Sep;97(39):e12608.
 5. Zhang C, Ma J, Wang W, Sun Y, Sun K. Lysyl oxidase blockade ameliorates anovulation in polycystic ovary syndrome. *Hum Reprod.* 2018 Nov 01;33(11):2096-2106.
 6. Norman RJ, Teede HJ. A new evidence-based guideline for assessment and management of polycystic ovary syndrome // *Med J Aust.* 2018 Sep 01;209(7):299-300.
 7. Hallajzadeh J, Khoramdad M, Karamzad N, Almasi-Hashiani A, Janati A, Ayubi E, Pakzad R, Sullman MJM, Safiri S. Metabolic syndrome and its components among women with polycystic ovary syndrome: a systematic review and meta-analysis // *J Cardiovasc Thorac Res.* 2018;10(2):56-69.
 8. Marciniak A, Lejman-Larysz K, Nawrocka-Rutkowska J, Brodowska A, Songin D. [Polycystic ovary syndrome - current state of knowledge] // *Pol Merkur Lekarski.* 2018 Jun 27;44(264):296-301.
 9. Sala Elpidio LN, de Alencar JB, Tsuneto PY, Alves HV, Trento Toretta M, It Taura SK, Laguila Visentainer JE, Sell AM. Killer-cell immunoglobulin-like receptors associated with polycystic ovary syndrome // *J Reprod Immunol.* 2018 Nov;130:1-6.
 10. Shorakae S, Ranasinha S, Abell S, Lambert G, Lambert E, de Courten B, Teede H. Inter-related effects of insulin resistance, hyperandrogenism, sympathetic dysfunction and chronic inflammation in PCOS // *Clin Endocrinol (Oxf).* 2018 Nov;89(5):628-633.
 11. Kılıç D, Güler T. Serum pregnancy associated placental protein-a (PAPP-A) levels are increased in polycystic ovary syndrome (PCOS) women with oligo-anovulation // *J Surg Med.* 2021;5(1):36-40.
 12. Inan C, Karadag C. Correlation between ovarian morphology and biochemical and hormonal parameters in polycystic ovary syndrome. *Pak J Med Sci.* 2016;32(3):742-5.
 13. F.I. Kulikova, R.Ya. Abdullaiev, A.G. Kyrychenko, T.V. Leshcheva, T.L. Kutsiak, J.M. Khvorostenko, I.N. Kikhtenko, V.F. Zavizion, S.I. Safarova. The cyclic changes in the endocervix in reproductive-age women // *Azerb Med Journal* 2024. №1. P. 79-84.
 14. Bello FA and Odeku AO. Polycystic ovaries. A common Feature in transvaginal scans of gynecological patients // *Annals of Ibadan Postgraduate Medicine* 13.2 (2015): 108-109.
 15. Dewailly D, Lujan ME, Carmina E, Cedars MI, Laven J, Norman RJ. Definition and significance of polycystic ovarian morphology: a task force report from the Androgen Excess and Polycystic Ovary Syndrome Society // *Hum Reprod Update.* 2014;20(3):334-52.
 16. Chun S. Inter-ovarian differences in ultrasound markers of ovarian size in women with polycystic ovary syndrome // *Clin Exp Reprod Med.* 2019;46(4):197-201.

СОНОГРАФИЧЕСКАЯ ХАРАКТЕРИСТИКА СТРУКТУРНО-ФУНКЦИОНАЛЬНОГО СОСТОЯНИЯ ЯИЧНИКОВ ПРИ СИНДРОМЕ ПОЛИКИСТОЗНЫХ ЯИЧНИКОВ

**Ф.И.Куликова¹, Р.Я.Абдуллаев², В.Г.Карпенко², Т.С.Головко³,
А.Г.Кириченко⁴, Т.В.Лещева⁵, М.А.Довгаль⁵, Н.В.Томах⁴, Д.П.Лещев⁵**

¹Днепропетровская областная клиническая больница, Днепр, Украина;

²Харьковский национальный медицинский университет, Харьков, Украина;

³Национальный институт рака, Киев, Украина;

⁴Украинский государственный научно-исследовательский институт
медико-социальных проблем инвалидности МЗ Украины; Днепр, Украина;

⁵Днепропетровский институт медицины и общественного здоровья, Днепр, Украина

Резюме. В статье представлены результаты дуплексного сканирования структурно-функциональных изменений яичников у женщин с синдромом поликистозных яичников (СПКЯ). С этой целью в исследование включены 124 пациенток в возрасте от 18 до 27 лет. У них объем яичников превышал 10 см³, количество фолликулов размерами 2-9 мм на одном сонографическом срезе было более 12 штуки. При динамическом наблюдении 92 женщин с отсутствием зреющего фолликула и наличием нерегулярного менструального цикла были включены в I группу (СПКЯ). А II группа (мультифолликулярные яичники – МФЯ) была составлена из 32 женщин, у которых в середине фолликулярной фазы отмечался зреющий или доминантный фолликул, однако овуляция не происходила. 28 женщин с нормальным менструальным циклом составили контрольную группу.

Сравнение результатов дуплексного сканирования показали, что среди женщин I группы (СПКЯ) по сравнению со II группой (МФЯ) объем яичников более 14 см³, количество фолликулов на одном

сонографическом срезе более 15 штуки, усиленная васкуляризация стромы яичников встречаются достоверно чаще. Во второй группе появление зреющего или доминантного фолликула указывает на то, что мультифолликулярность яичников носит функциональный характер, а это не есть классический поликистоз.

For correspondence:

Kulicova Faina Iosifovna, Department of Radiology of Dnipro Institute of Medicine and Public Health. Dnipro, Ukraine

E-mail: 19.11.faina@gmail.com